



A. Khalil

Femme de 50 ans

Bilan TDM d'un cancer du sein



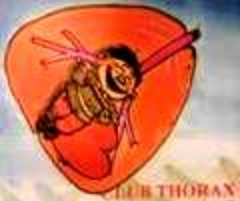

Image non GE

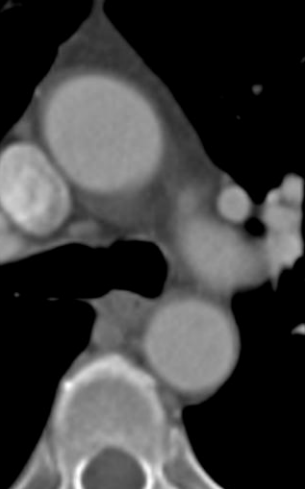

Image non GE

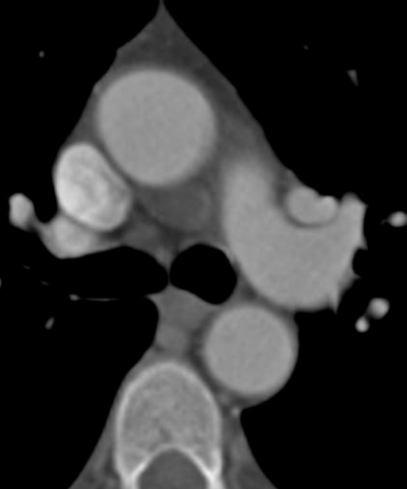

Image non GE

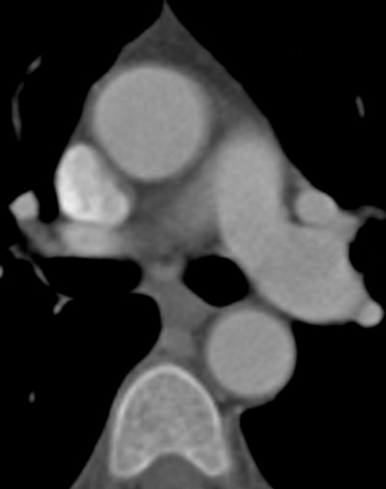

Image non GE

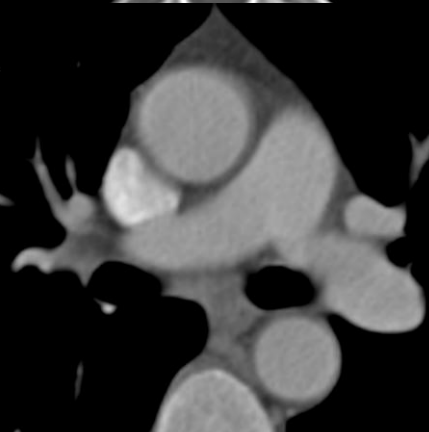

Image non GE

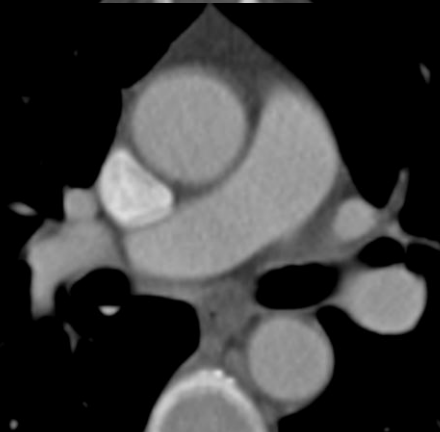

Image non GE

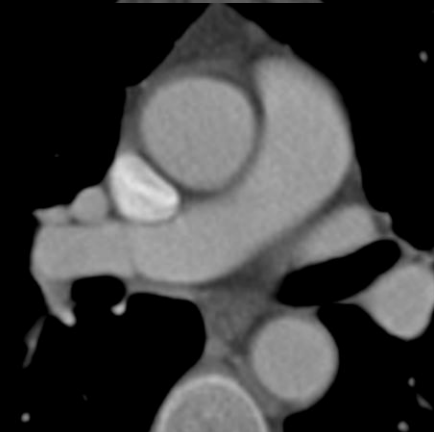

Image non GE

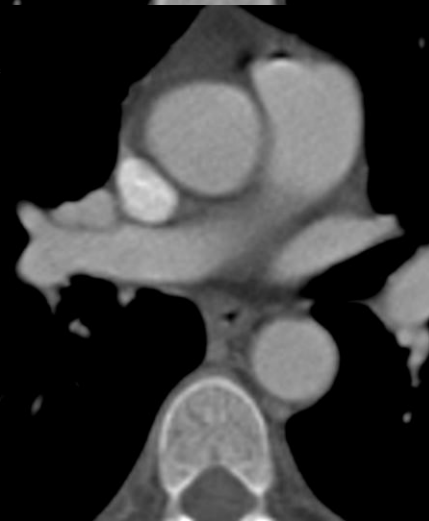

Image non GE

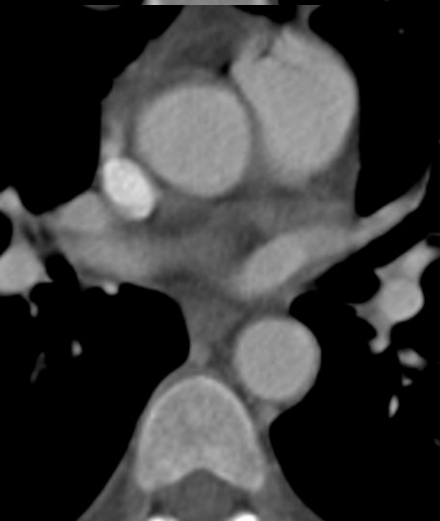

Image non GE







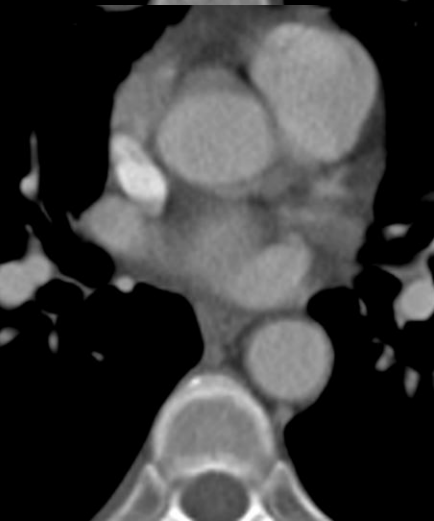

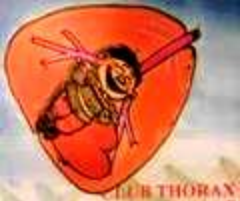

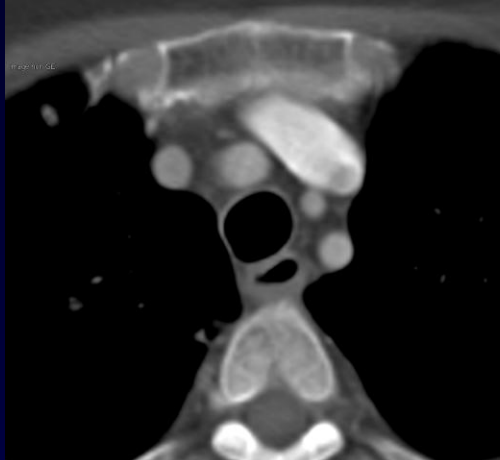

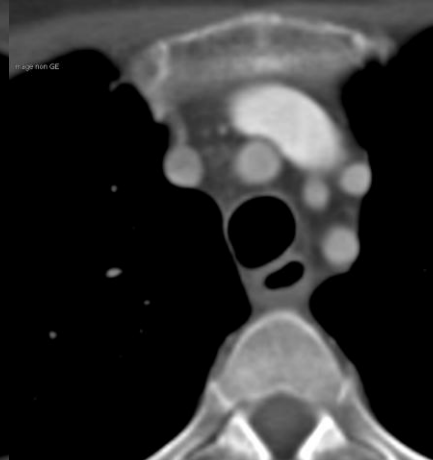

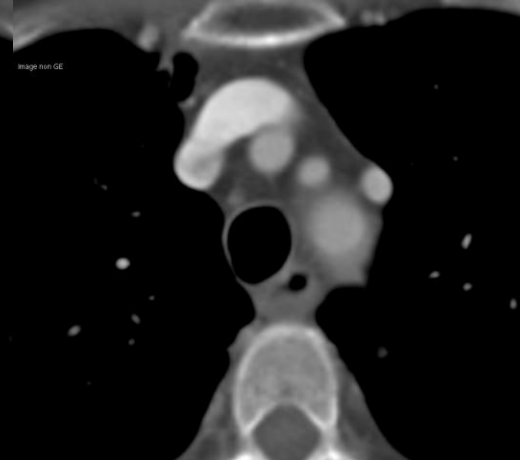

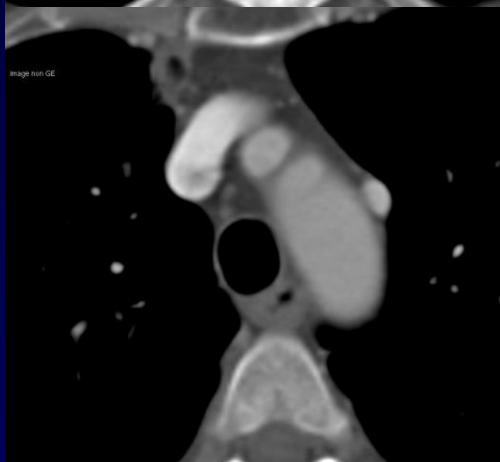

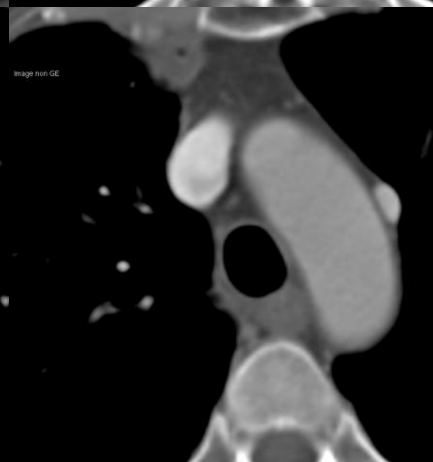

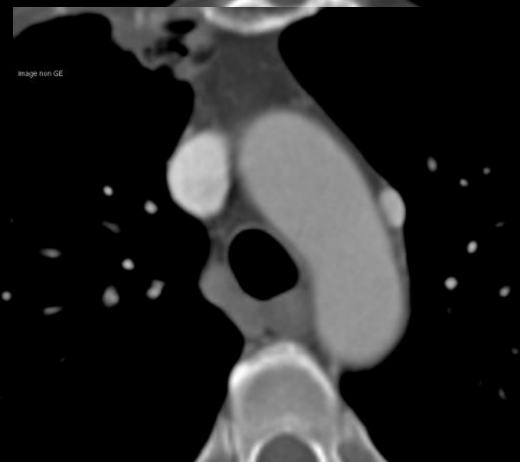

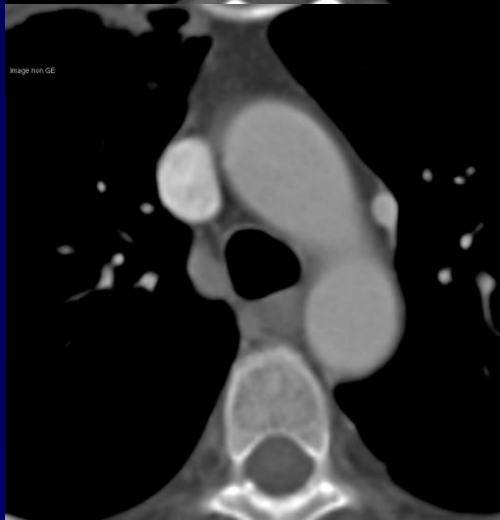

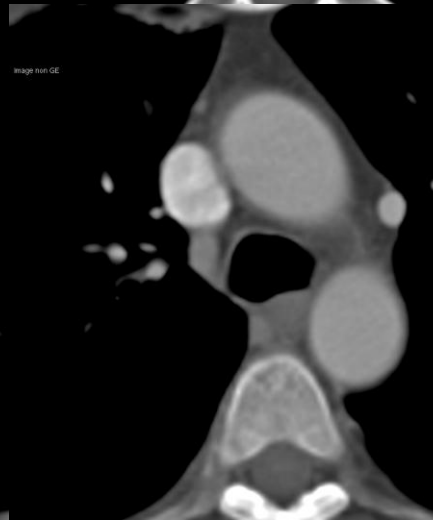

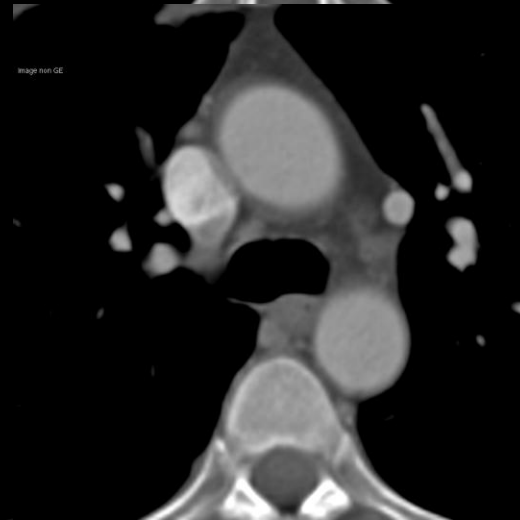

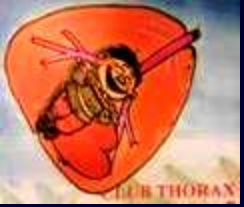

Diagnostic ?





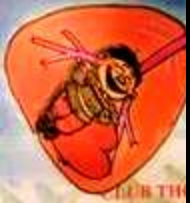

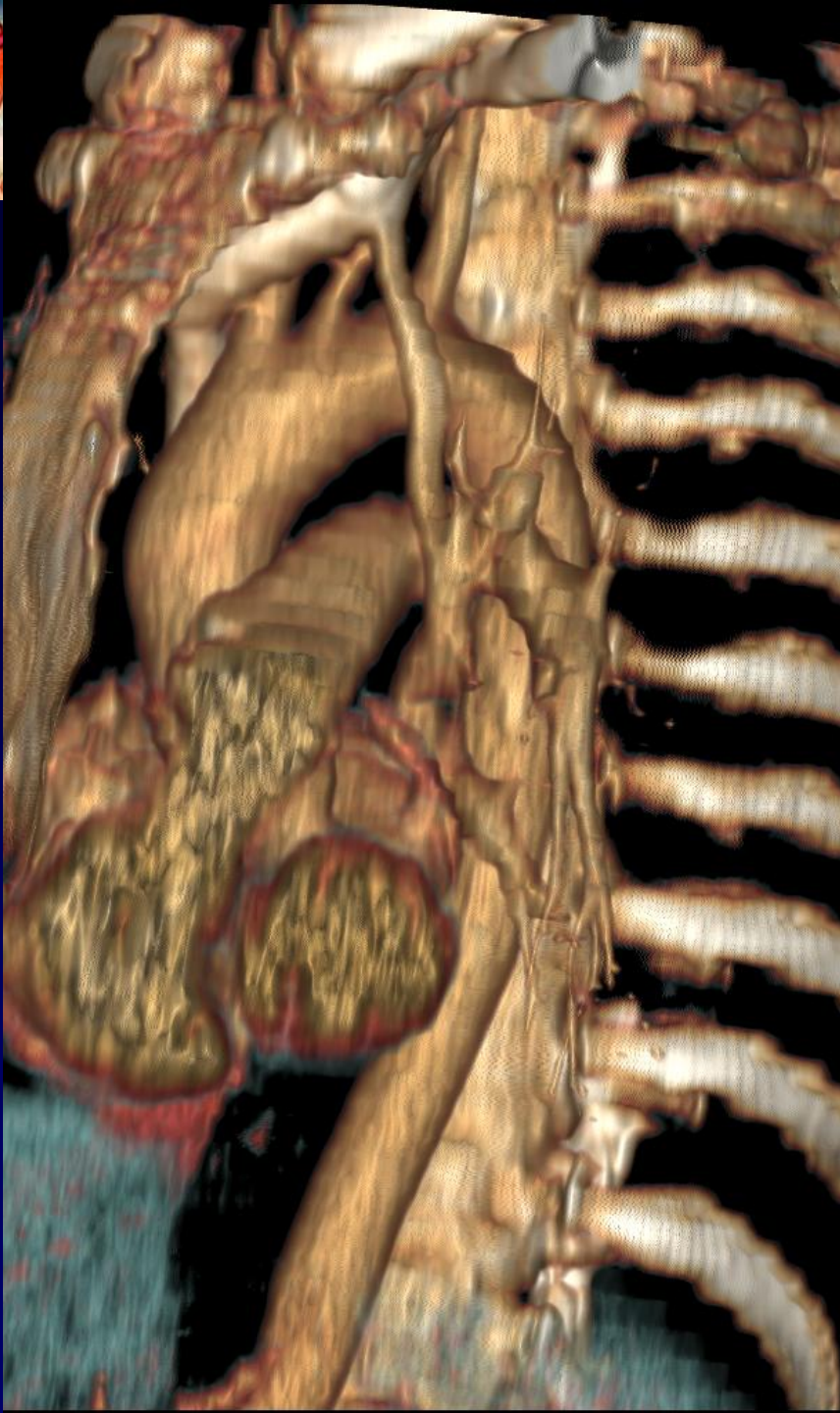

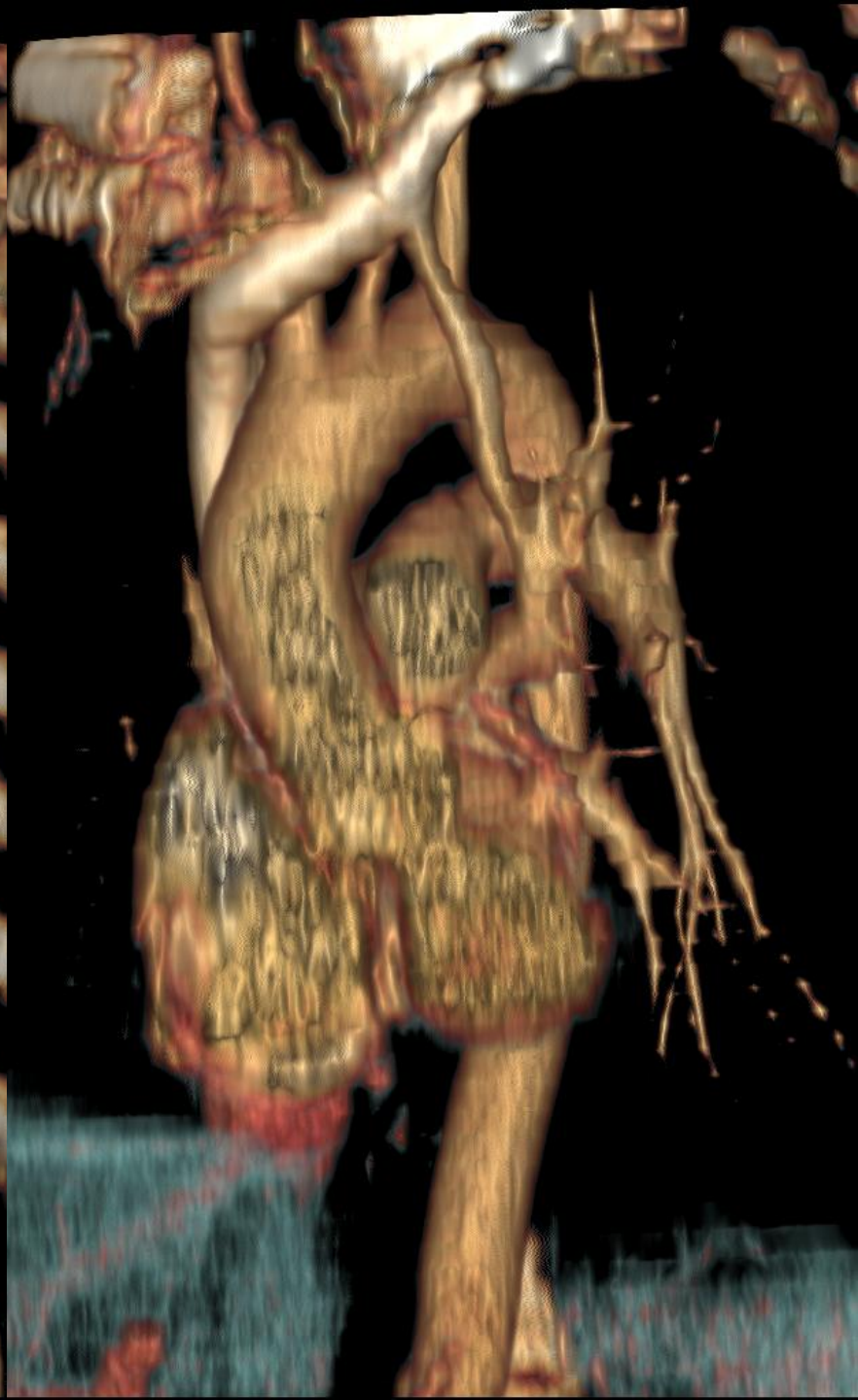

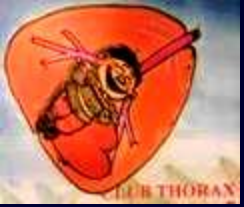

Diagnostic

Double Veine cave supérieure avec une VCS gauche se drainant dans la VPSG